

Basic Information:

Name: Waleed Fathy

Title: Associate Professor

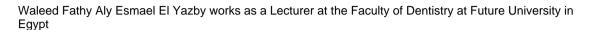



Education:					
Certificate	Major	University	Year		
PhD	Oral & Maxillofacial Surgery	Suez Canal University - Faculty of dentistry	2016		
Masters	Oral and Maxillofacial surgery	Cairo University - Faculty of Oral and Dental Medicine	2010		
Bachelor		Cairo University - Faculty of Oral and Dental Medicine	2000		

Teaching Experience:				
Name Of Organization	Position	From Date	To Date	
FUE	Associate Professor	02/10/2011	Current	
October 6th University	Assistant Lecturer	01/01/2005	01/01/2011	

Researches / Publications:

Assessment of bone gain and neurosensory affection with the sandwich osteotomy technique for vertically deficient posterior mandible using a full digital workflow versus conventional protocol: A randomized split mouth study

assessment of bone gain and neurosensory affection with the sandwich osteotomy technique for vertically deficient posterior mandibule using a full digital workflow versus conventional protocol:A randomized split mouth study

Expression of Vimentin, BMA and TGF- An Different Grades of Oral Squamous Cell Carcinoma

Simultaneous 3D Reconstruction and Implant Placement Using Allogenic Laminar Bone Membranes in Atrophic Mandible. A Comparative Clinical Study

Treatment of Implant Labial Soft Tissue Dehiscence with Guided Bone Regeneration vs Subepithelial Connective Tissue Graft. A Randomized Clinical Trial

Temporomandibular joint chronic closed lock: Spontaneous resolution following surgical arthroscopy

Clinical Assesement of the efficacy of Botulinum Toxin Type A in the treatment of chronic recurrent temporomandibular joint dislocation.

Clinical Assesement of the efficacy of Botulinum Toxin Type A in the treatment of chronic recurrent temporomandibular joint dislocation

Simultaneous 3D Reconstruction and Implant Placement Using Allogenic Laminar Bone Membranes in Atrophic Mandible. A Comparative Clinical Study

Other:

CLINICAL AND RADIOGRAPHIC ASSESSMENT OF THE EFFECTIVENESS OF DECOMPRESSION AS TREATMENT OF PEDIATRIC MANDIBULAR RADICULAR CYST

Temporomandibular Joint arthroscopy